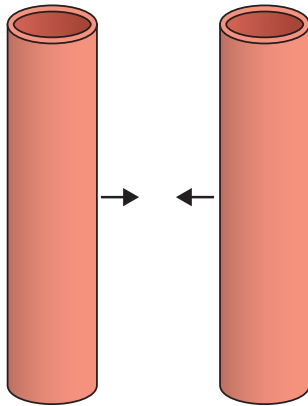
ventrale Aorten = Endothelschläuche



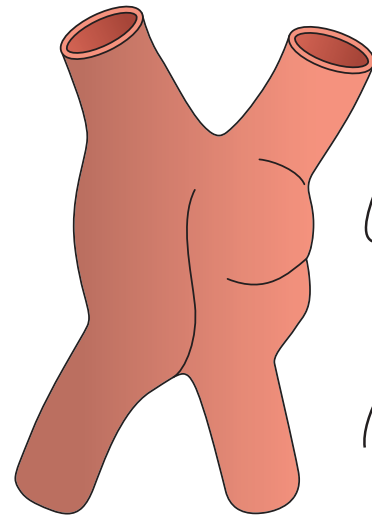

verschmolzene ventrale Aorten
= Herzschlauch
(bereits Eigenfrequenz)



An1-13a-1



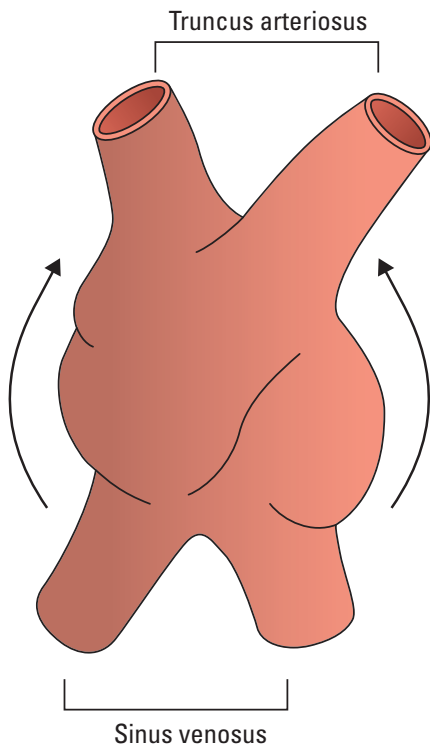

Herzschleife

Umlagerung der kaudalen
Strohbahnen nach kranial

Ansicht von lateral



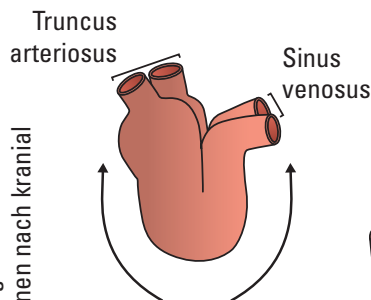

Ansicht von ventral

