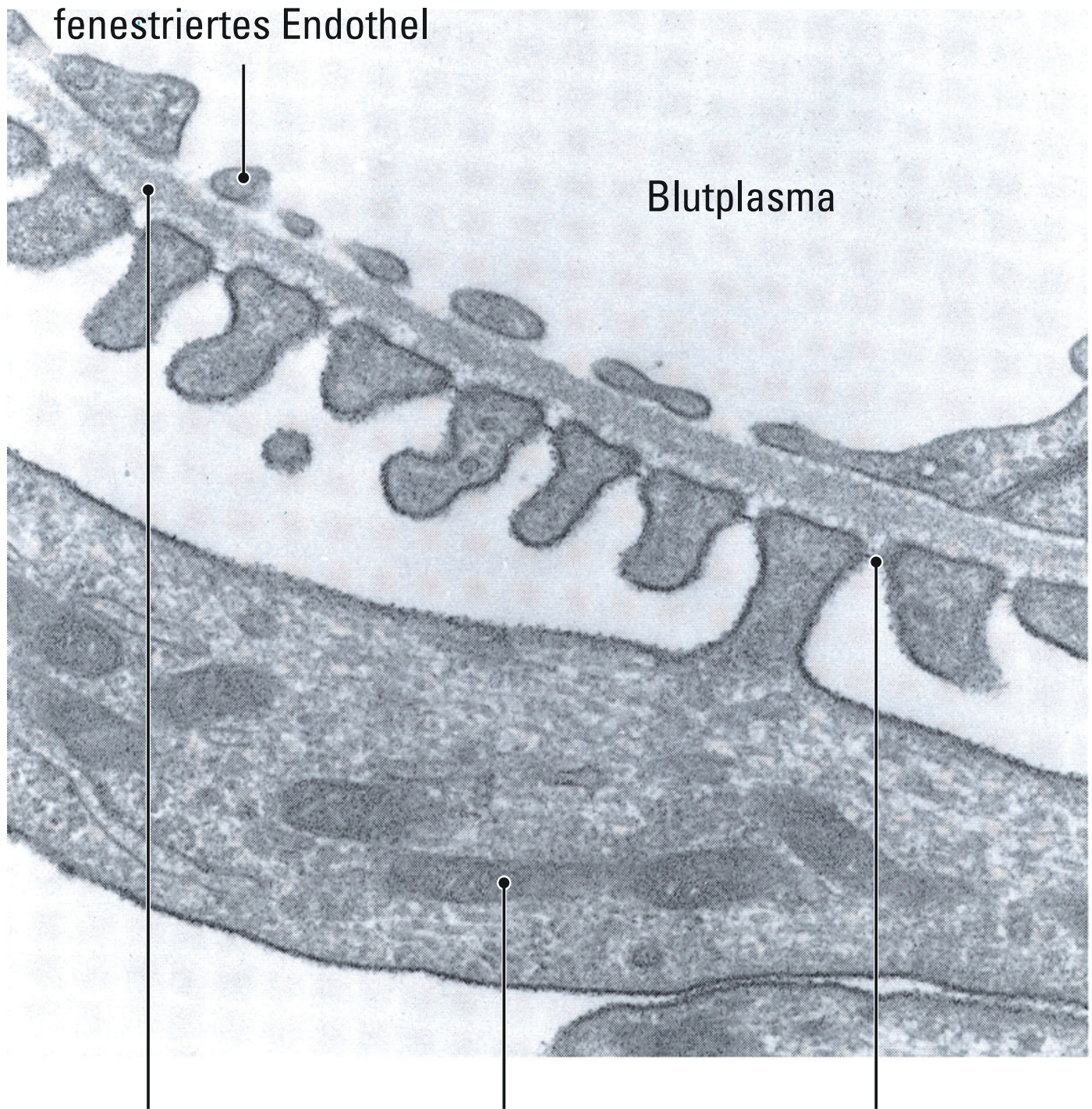




fenestriertes Endothel

Blutplasma

glomeruläre
Basalmembran

(Lamina rara interna,
Lamina densa,
Lamina rara externa)

Podozyt

Schlitzmembran

Hi3-18b-1