Skriptenreihe

Band Anatomie 3 / Abbildung 23



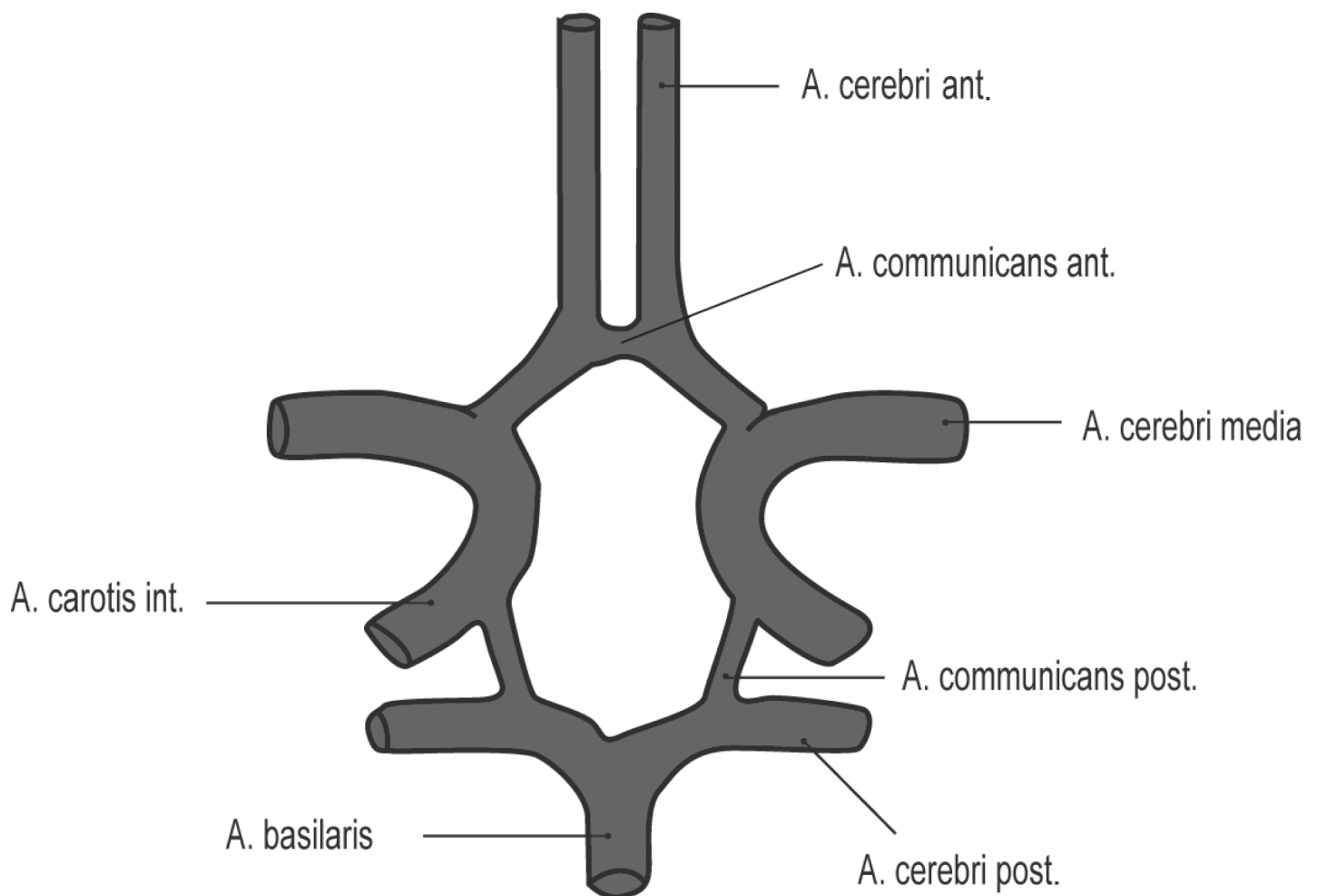

© MEDI-LEARN

Circulus arteriosus cerebri (=Willisi)