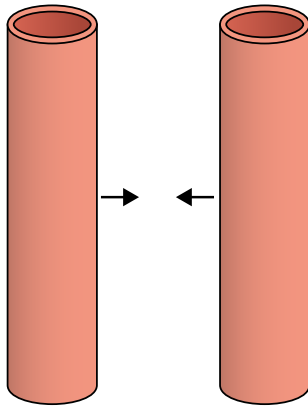
ventrale Aorten = Endothelschläuche



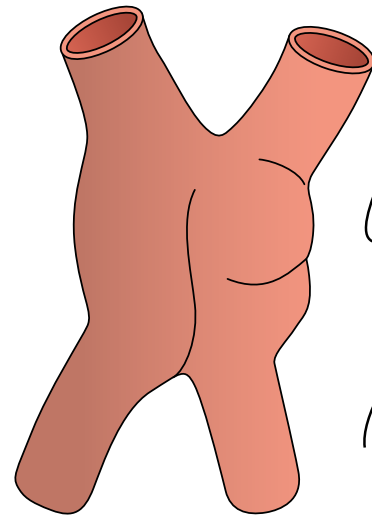

verschmolzene ventrale Aorten
= Herzschlauch
(bereits Eigenfrequenz)



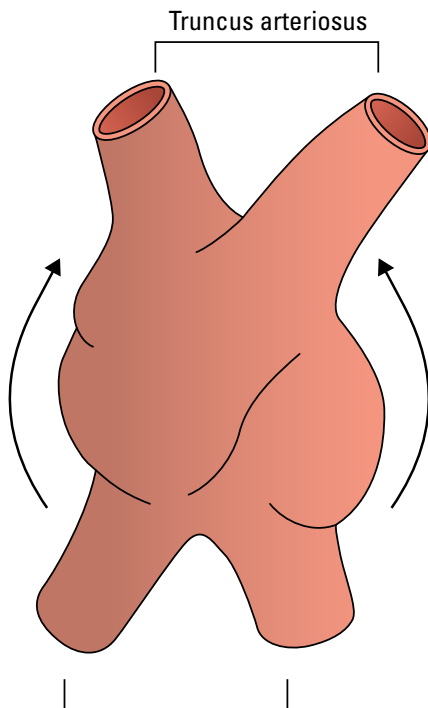

Sinus venosus

Herzschleife

Ansicht von lateral



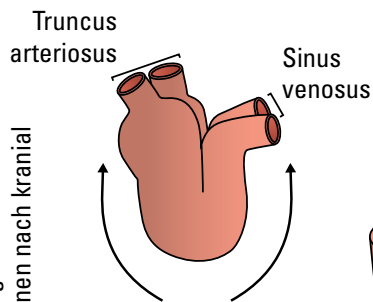

Ansicht von ventral

