Skriptenreihe

Band Histologie 1 / Abbildung 21



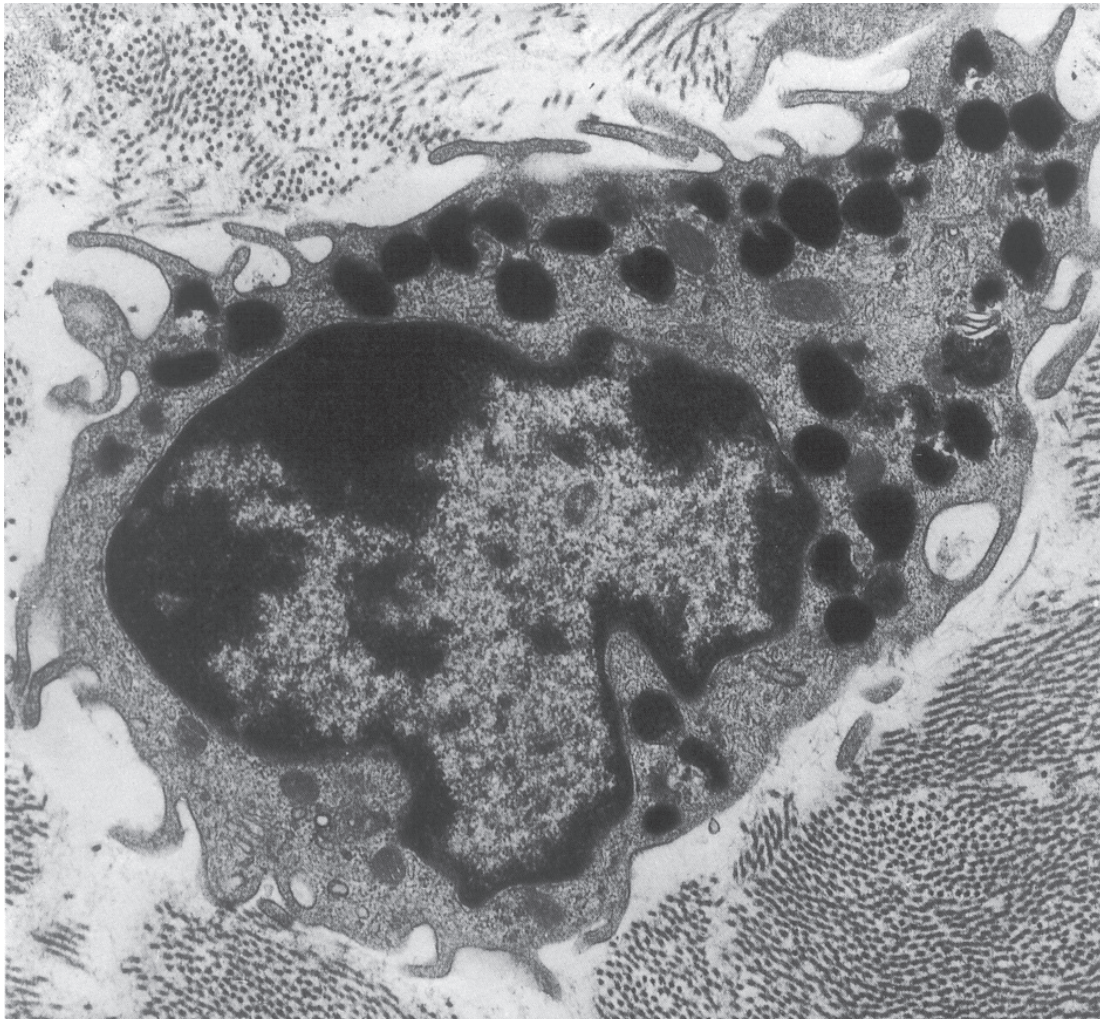

© MEDI-LEARN

Mastzelle in der Lamina propria der Trachea