Skriptenreihe

Band Histologie 1 / Abbildung 42



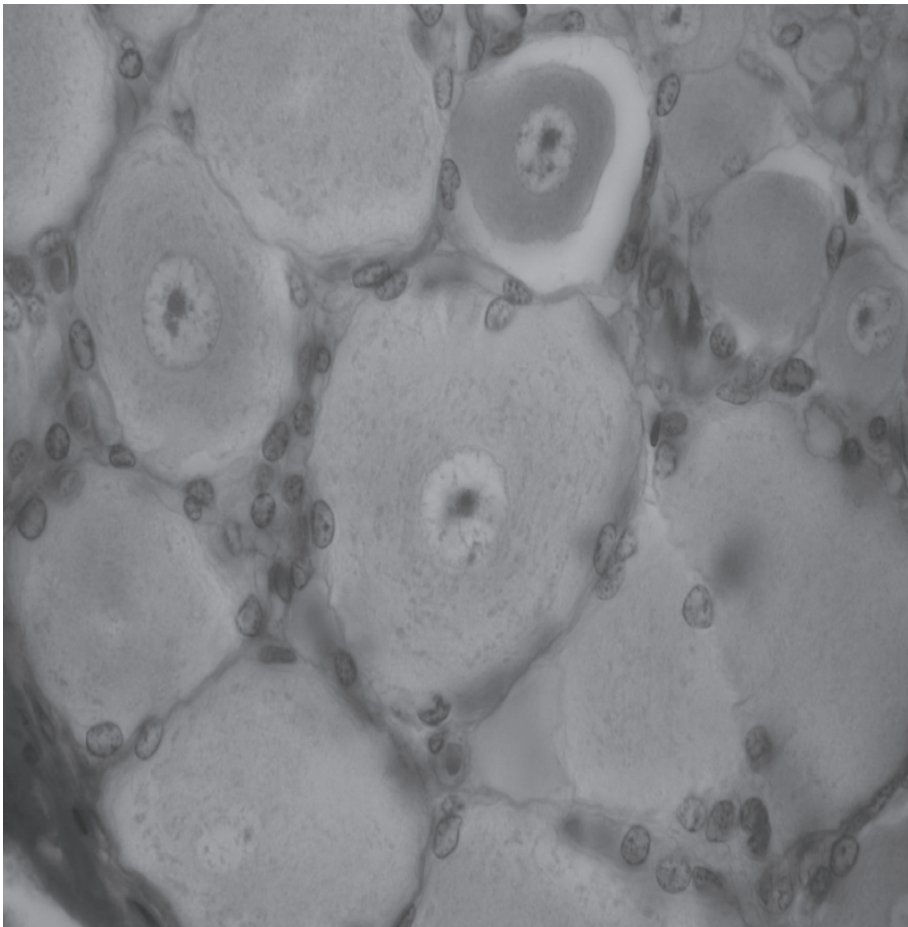

© MEDI-LEARN

Pseudounipolare Nervenzellen im Spinalganglion