Skriptenreihe

Band Anatomie 1 / Abbildung 13a-d

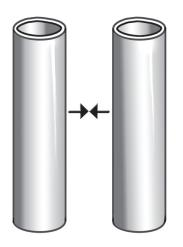

ventrale Aorten= Endothelschläuche



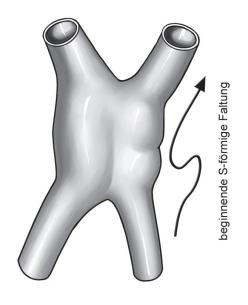

verschmolzene ventrale Aorten = Herzschlauch (bereits Eigenfrequenz)





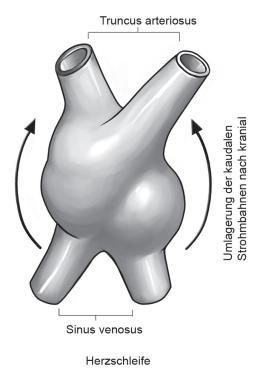

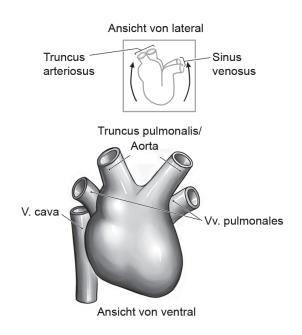

© MEDI-LEARN