Skriptenreihe

Band Anatomie 3 / Abbildung 1



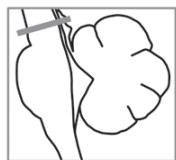

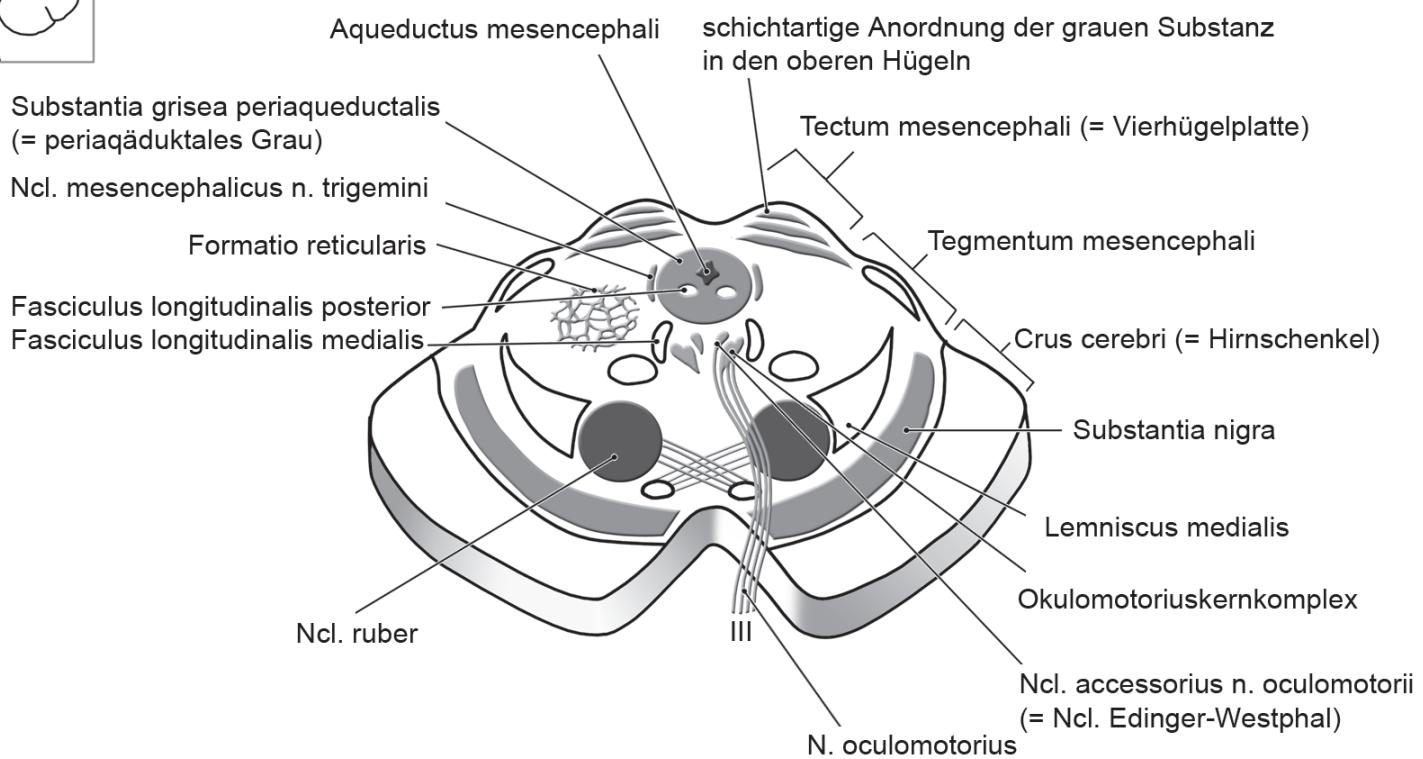

Querschnitt durch das Mittelhirn in Höhe der Colliculi superiores