## Skriptenreihe

## Band Anatomie 1 / Abbildung 13a - 13d





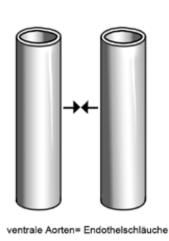

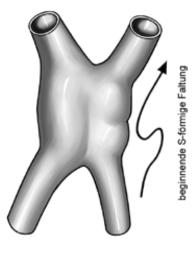

verschmolzene ventrale Aorten = Herzschlauch (bereits Eigenfrequenz)





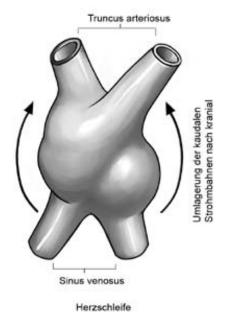

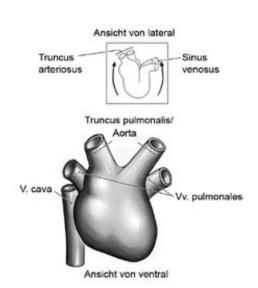

© MEDI-LEARN