Skriptenreihe

Band Anatomie 4 / Abbildung 11

M. sternohyoideus



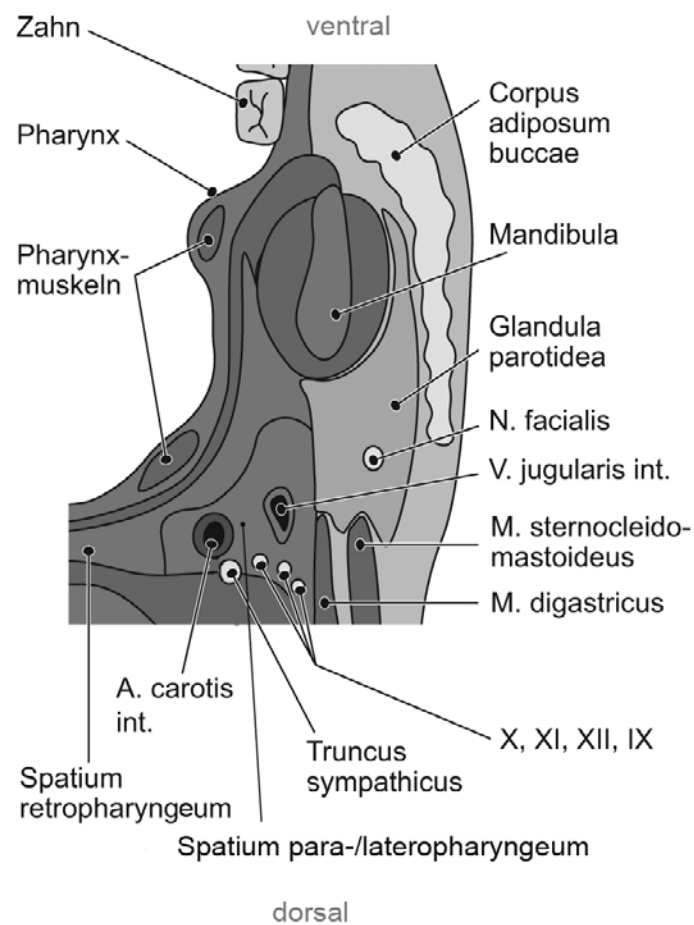

© MEDI-LEARN

Spatium para-/lateropharyngeum, Blick von kranial