Skriptenreihe

Band Anatomie 4 / Abbildung 34



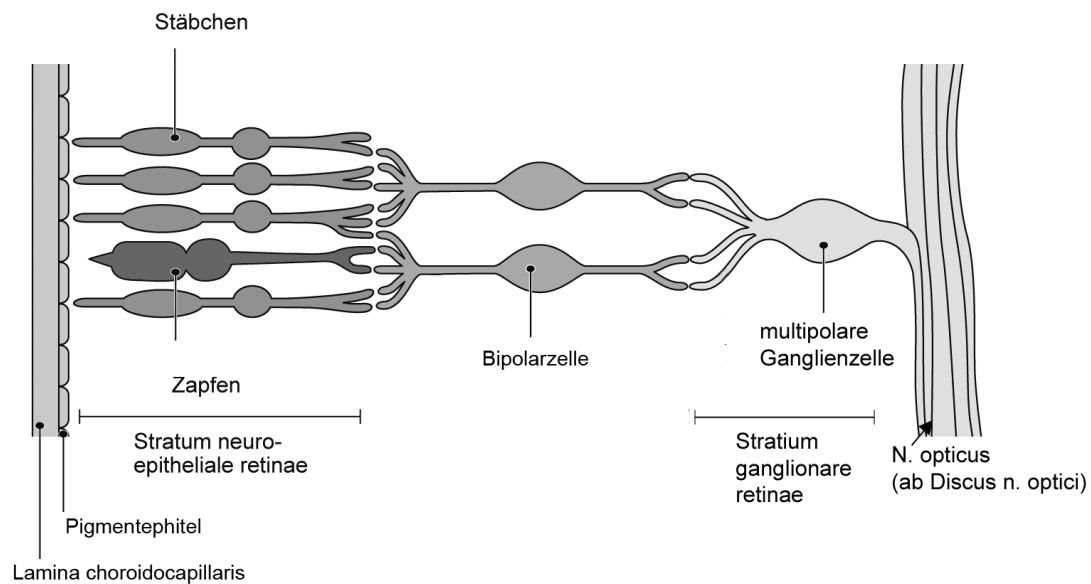

© MEDI-LEARN

Nervus opticus, Beginn in der Retina