Skriptenreihe

Band Anatomie 5 / Abbildung 3

Scharniergelenk



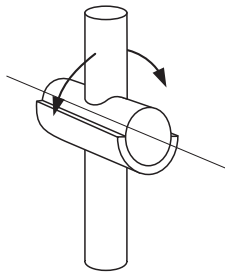

Radgelenk



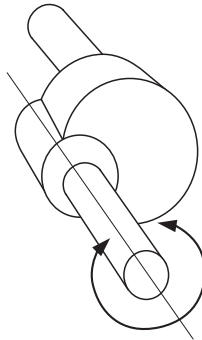

Eigelenk



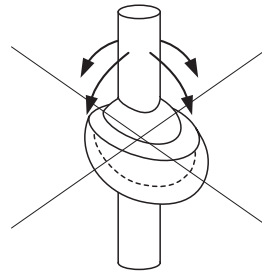

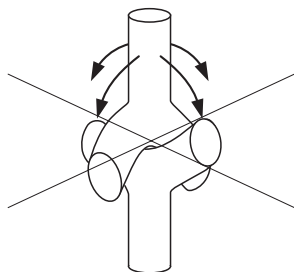

Sattelgelenk



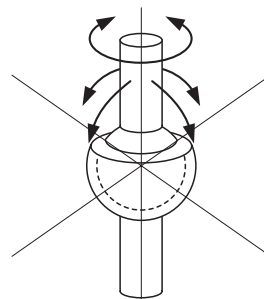

Kugelgelenk