Skriptenreihe

Band Histologie 1 / Abbildung 38



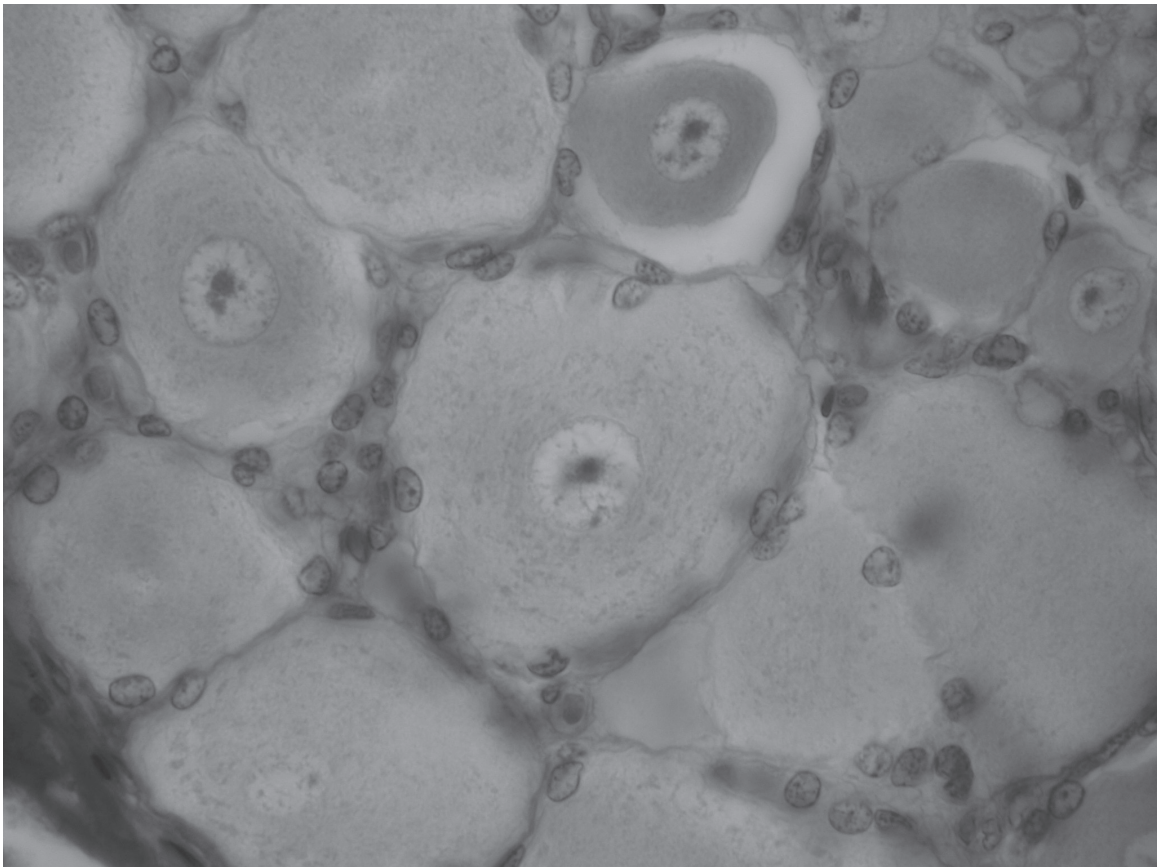

© MEDI-LEARN

Pseudounipolare Nervenzellen im Spinalganglion