Band Histologie 1 / Abbildung 9

Lichtmikroskopie



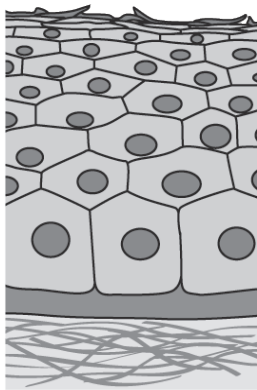

Elektronenmikroskopie



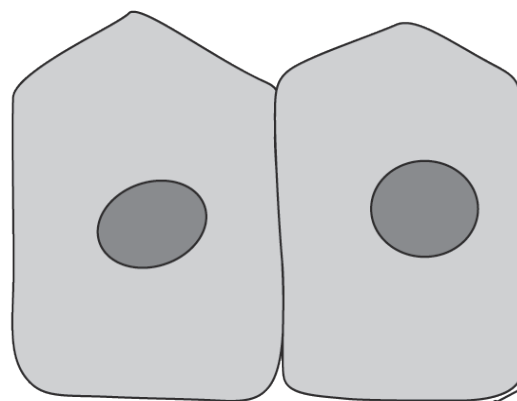

Basalmembran:

Lamina rara externa

Lamina densa
(Basallamina)
[Kollagen Typ IV]

Lamina rara interna

Lamina fibroreticularis
[Kollagen Typ III]

Lamina propria
[Kollagen Typ I]